ECG PUZZLER

A regular feature of the American Journal of Critical Care, the ECG Puzzler addresses ECG interpretation for clinical practice. We welcome letters to the Editors regarding this feature.

ECG Changes During Induced Hypothermia After Cardiac Arrest

Michele M. Pelter, RN, PhD, Teri M. Kozik, RN, MS, Mary G. Carey, RN, PhD. From Renown Regional Medical Center and Orvis School of Nursing, University of Nevada, Reno (MMP), Saint Mary's Regional Medical Center, Reno, Nev (TMK), and School of Nursing, State University of New York at Buffalo (MGC).

Scenario: These ECG strips are from a 56-year-old man brought to the emergency department after sudden cardiac arrest (SCA). Approximately 7 minutes had elapsed before life support was provided. His initial rhythm was ventricular fibrillation, which returned to sinus rhythm after defibrillation. The patient received rou-

tine post-SCA treatment and hypothermia was induced to improve cerebral resuscitation. The top strip was obtained in the emergency department before hypothermia was induced (core temperature, 37.2°C). The bottom strip was obtained in the intensive care unit after several hours of induced hypothermia therapy (core temperature, 33°C).

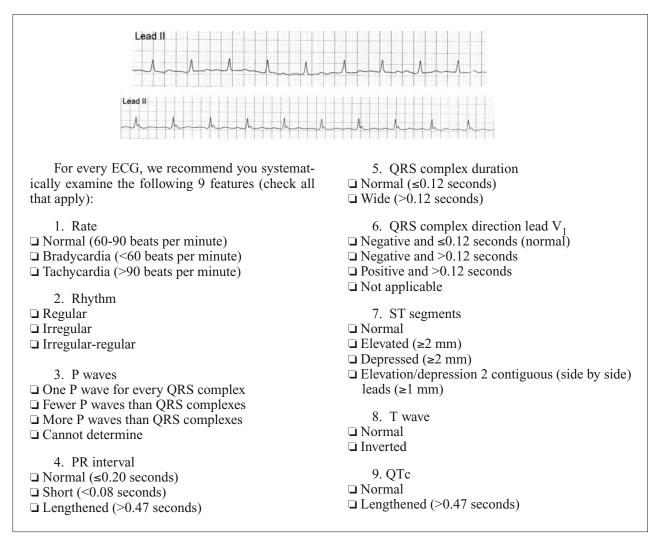

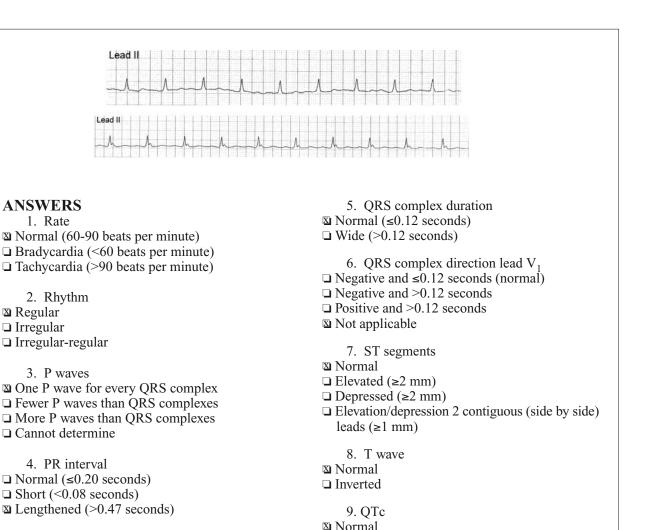

Interpretation: The top strip shows sinus rhythm with a first-degree atrioventricular block and lengthened QT interval. The bottom strip shows sinus rhythm with first-degree atrioventricular block with J waves indicating hypothermia and lengthened QT interval.

Rationale

A J wave is clearly seen in the bottom strip between the QRS complex and the early portion of the ST segment. Hypothermic J waves, also called Osborne waves after the scientist who described their presence in hypothermia, appear as core body temperature decreases. Nonhypothermic J waves can occur in patients with electrolyte disturbances, cerebral brain injury, Prinzmetal angina, myocardial ischemia, ventricular fibrillation, and Brugada syndrome. Prolongation of the PR interval and QTc are often seen in hypothermia. In this example, the J waves are most likely the result of induced hypothermia. As the J wave increases in height, the T wave may flatten out or even become inverted,

which may make measuring the QT interval difficult. Hypothermic J waves are reversible, but can persist for 12 to 24 hours after core temperature is restored.

Nursing Actions

☐ Lengthened (>0.47 seconds)

Recent guidelines from the American Heart Association state that induced hypothermia (32°C to 34°C) should be used in adult patients because it mitigates brain damage significantly after SCA. Therefore, nurses working with patients treated with induced hypothermia should be aware of the possible ECG changes that may occur. Although the association of hypothermic J waves and arrhythmias is uncertain, patients should be monitored carefully. Because acute ischemia can be a cause of SCA, this patient also should be monitored closely for changes in the ST segment suggestive of ischemia. In ischemia one would expect the ST-segment changes to occur in specific leads that correspond to the occluded artery, whereas the J waves would be visible in multiple ECG leads.

Copyright of American Journal of Critical Care is the property of American Association of Critical Care Nurses and its content may not be copied or emailed to multiple sites or posted to a listsery without the copyright holder's express written permission. However, users may print, download, or email articles for individual use.